

FIG 1

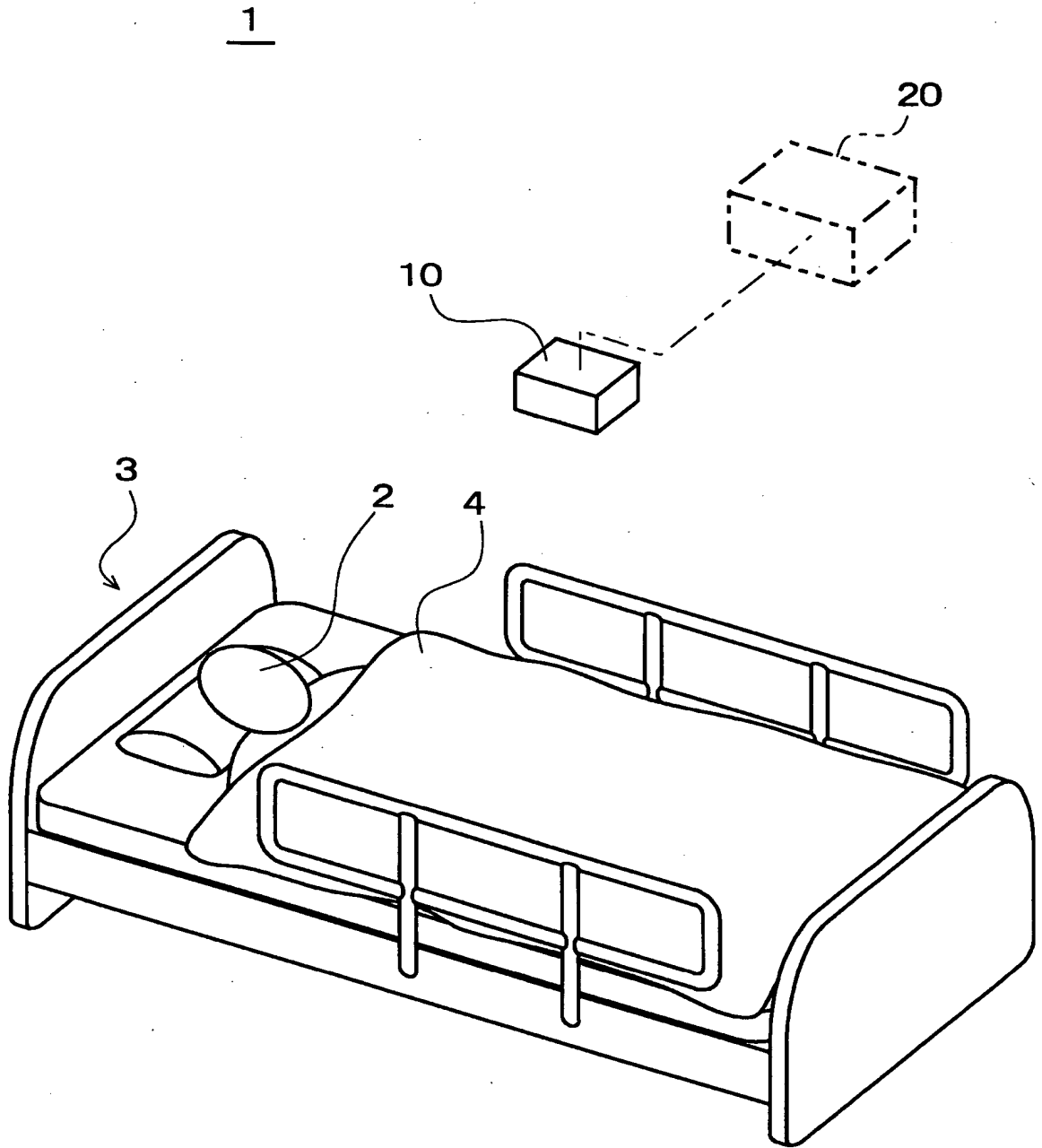

FIG 3



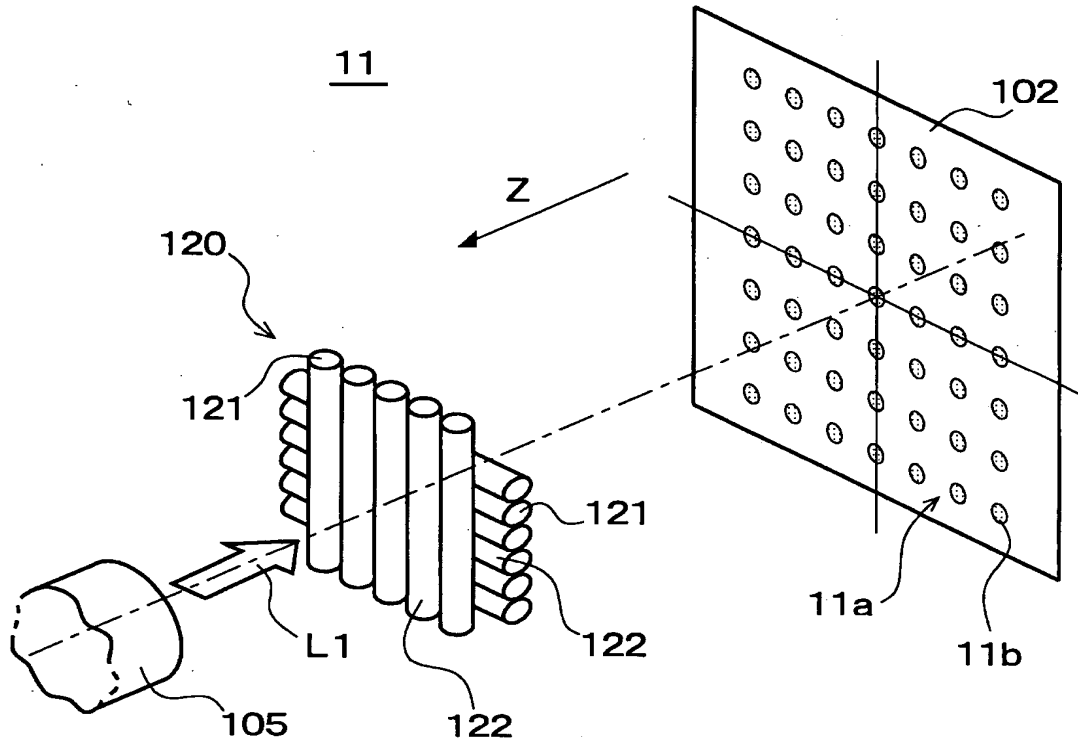

4/14

FIG 4

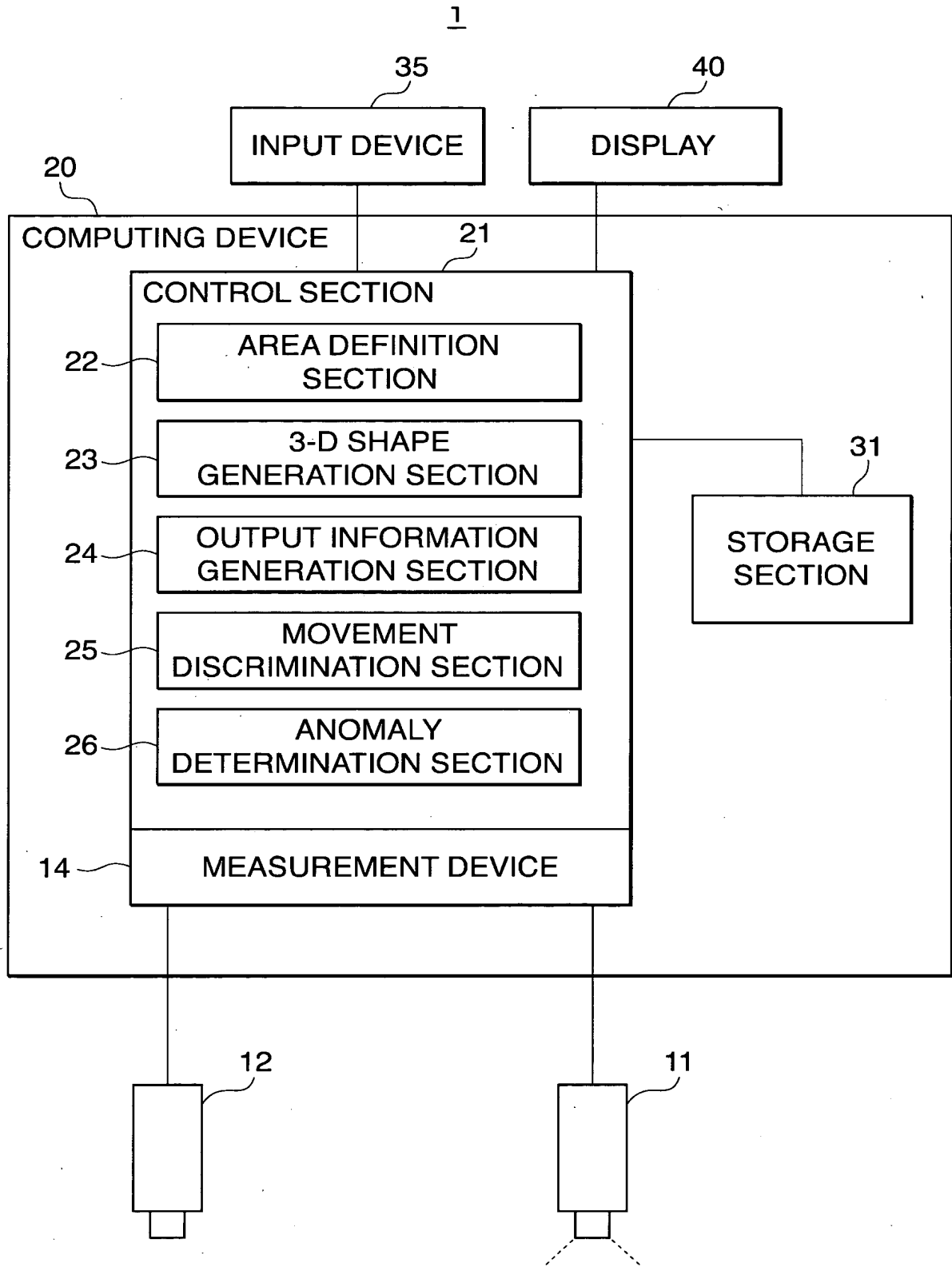

FIG 5

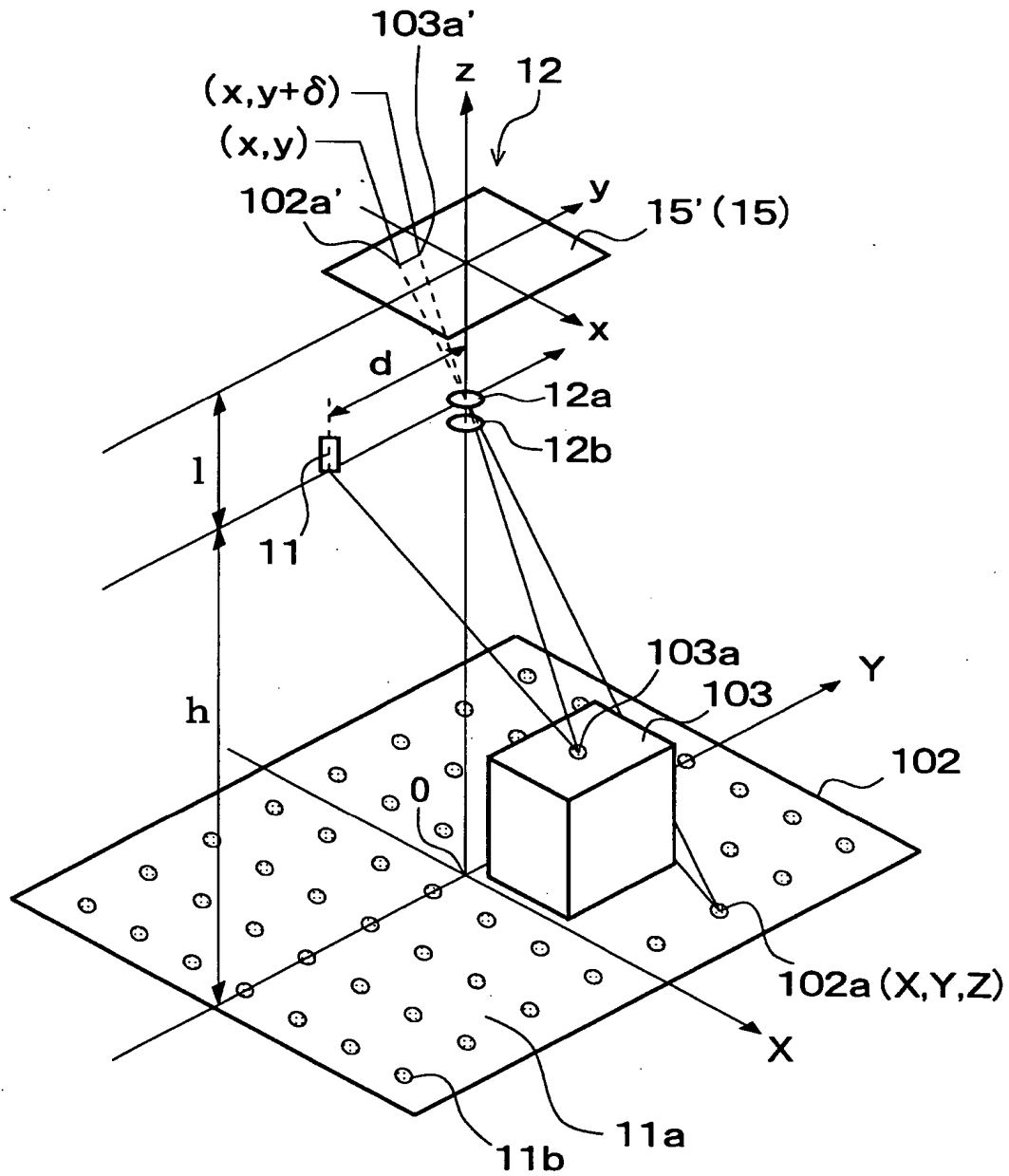

FIG 6



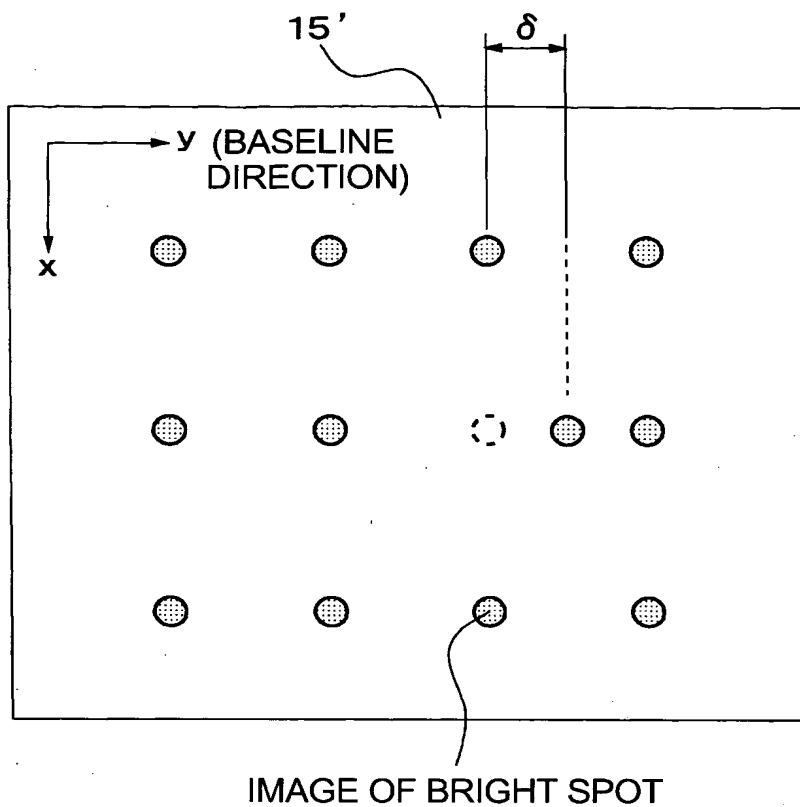

//14

FIG 7

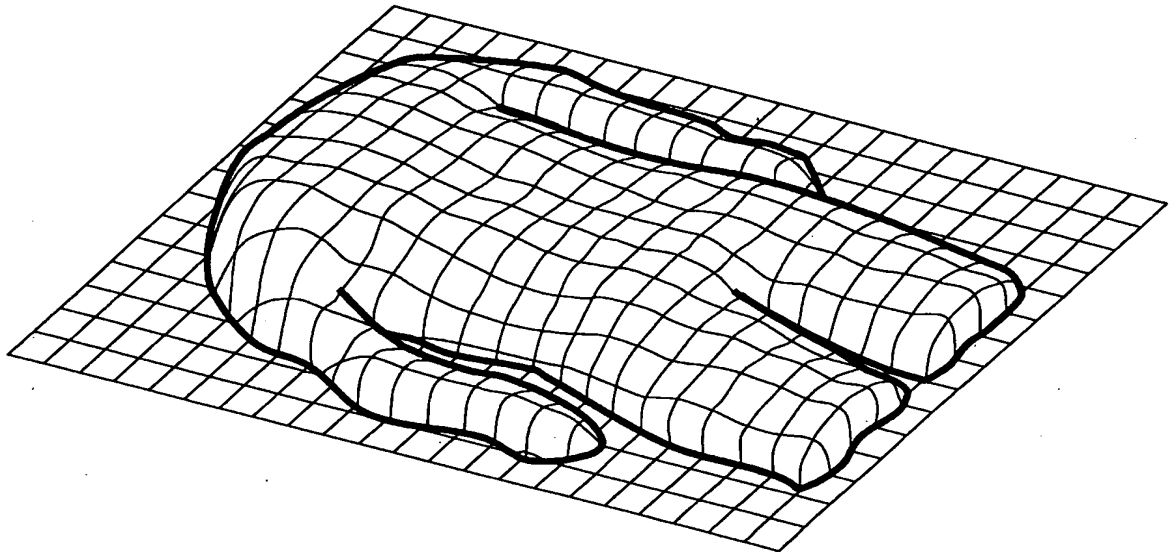

FIG 8

(a)



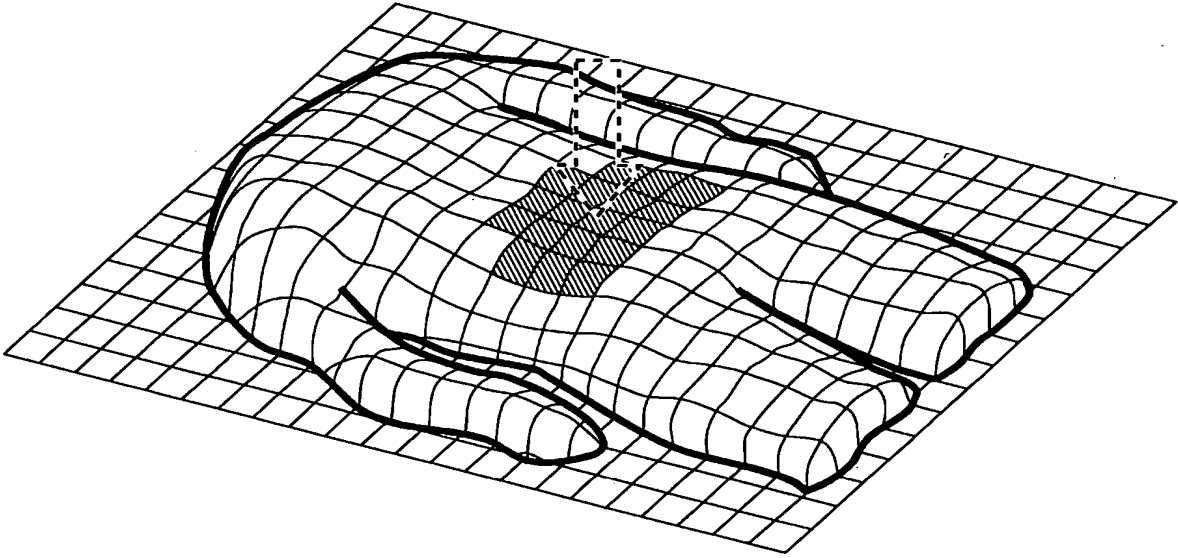

(b)



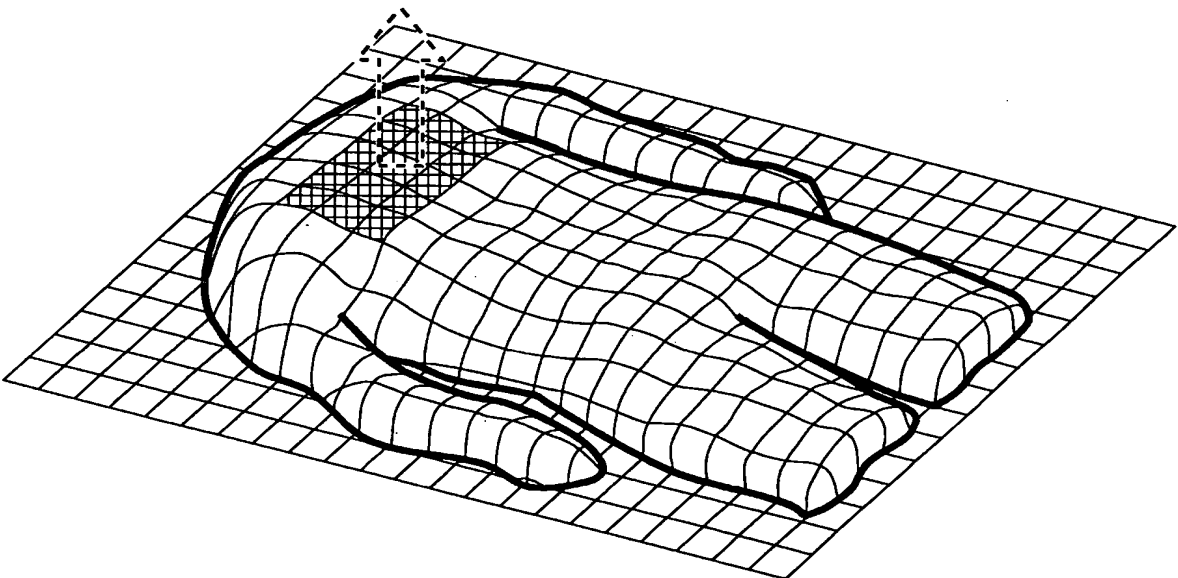

9/14

FIG 9

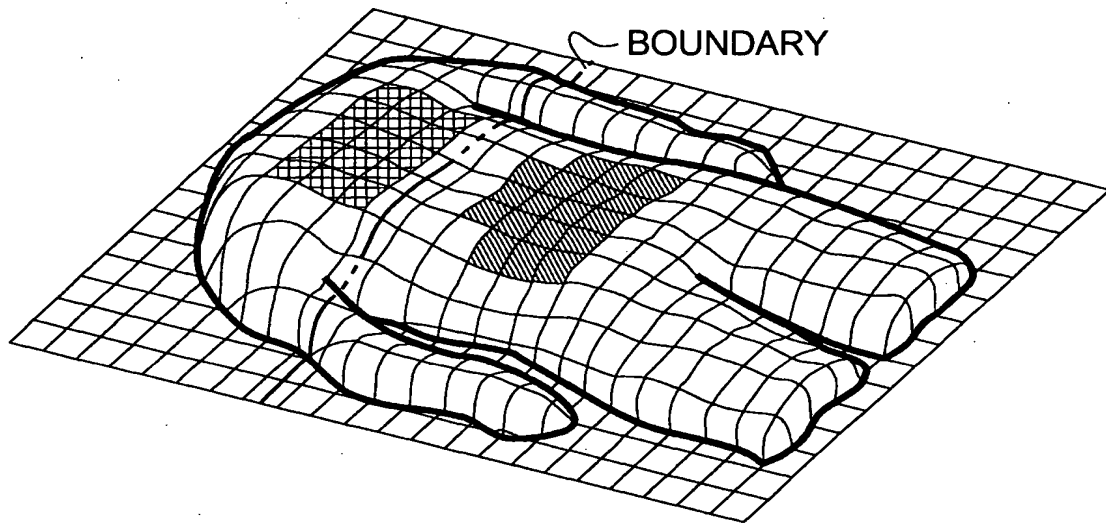

FIG 10



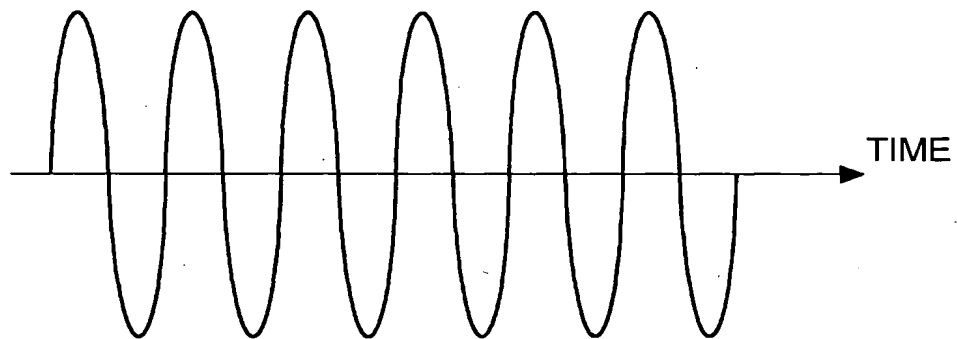

10/14

FIG 11

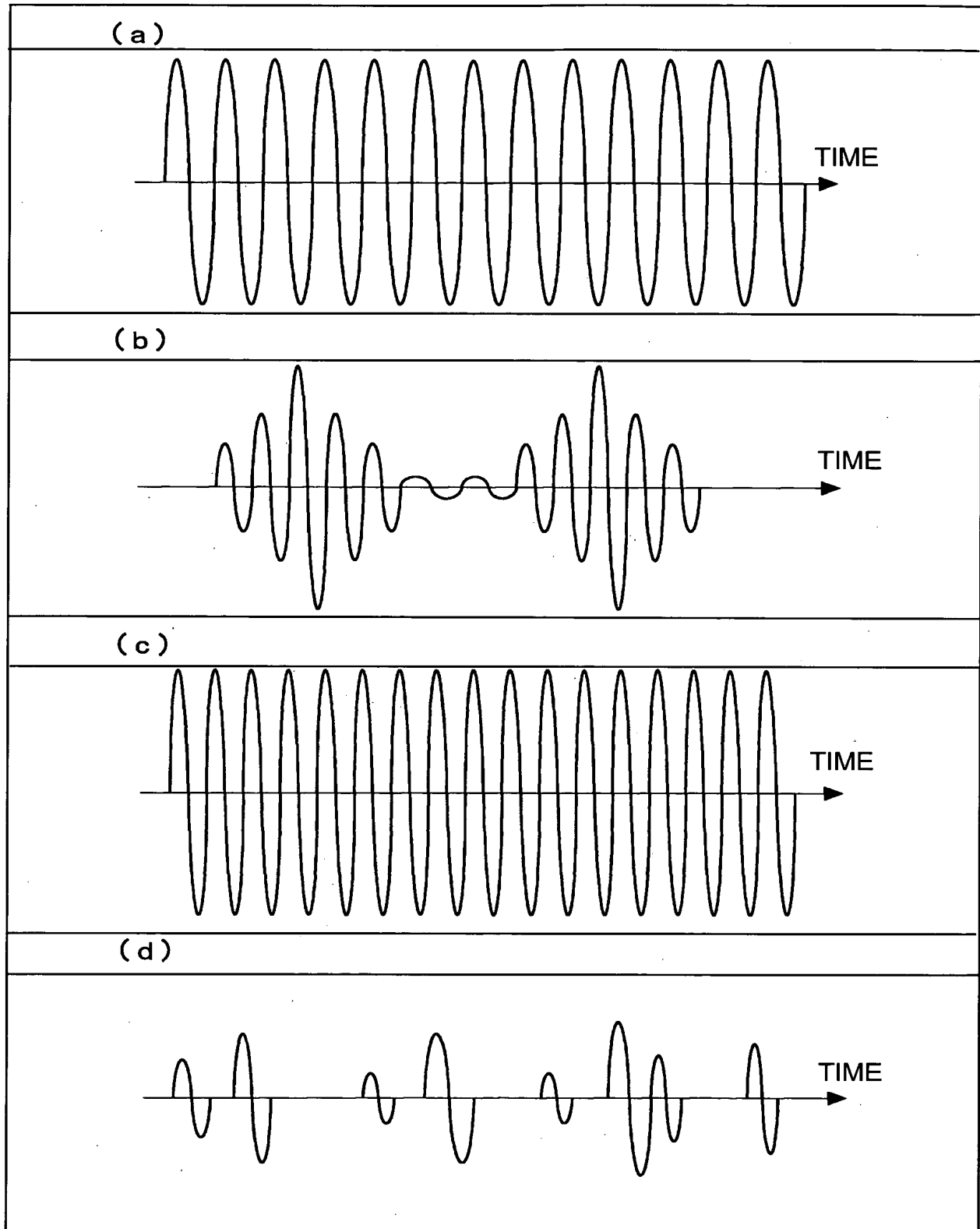

FIG 12

CHEYNE-STOKES BREATHING	DISORDERS IN THE BOTH SIDES OF CEREBRAL SUBCORTICES AND IN DIENCEPHALON
CENTRAL HYPERVENTILATION	DISORDERS FROM LOWER MESENCEPHALON TO UPPER PONS
ATAXIC BREATHING	DISORDERS FROM LOWER PONS TO UPPER MEDULLA OBLONGATA
KUSSMAUL BREATHING	DIABETIC COMA OR UREMIA

12/14

FIG 13

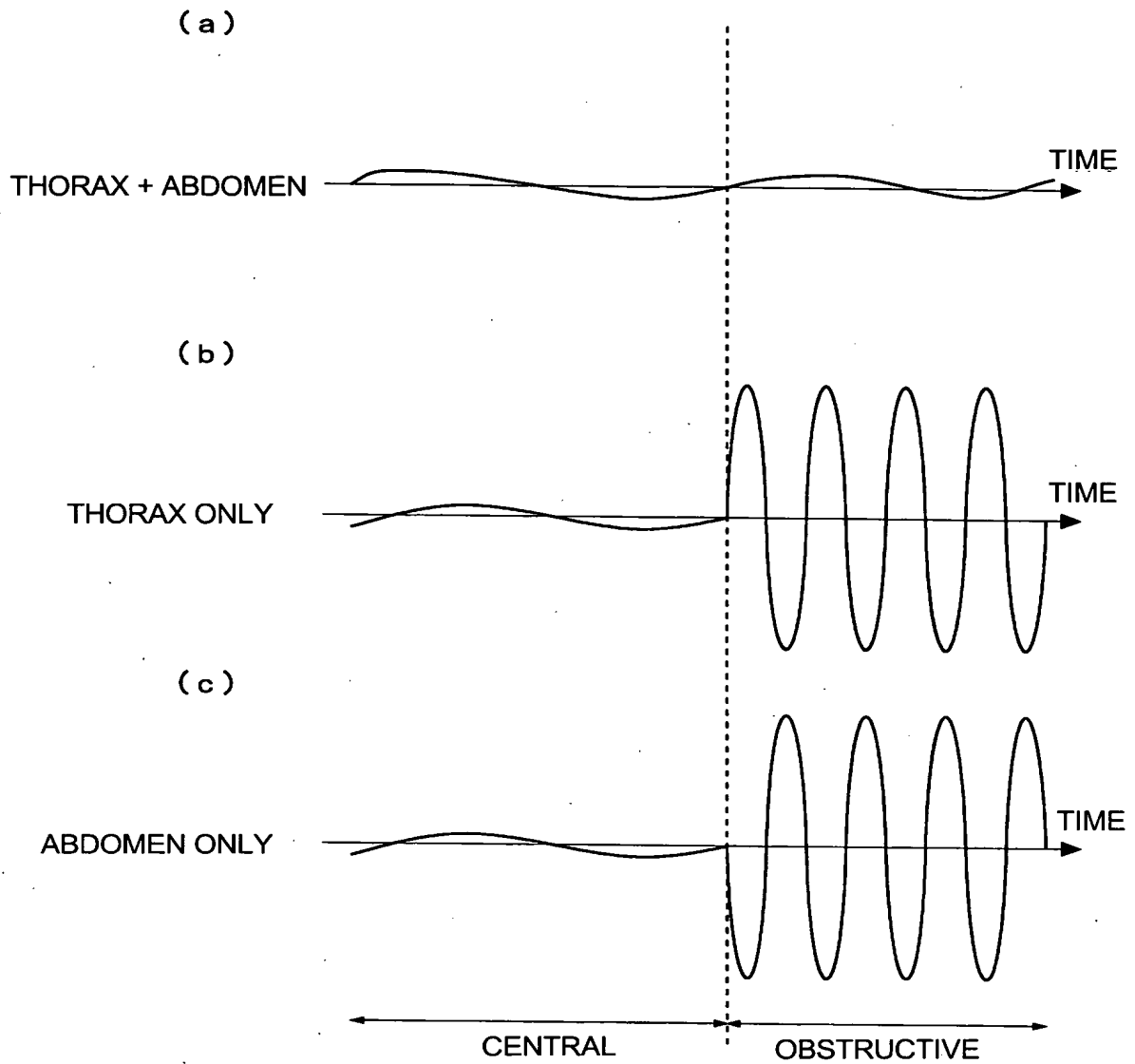

FIG 14



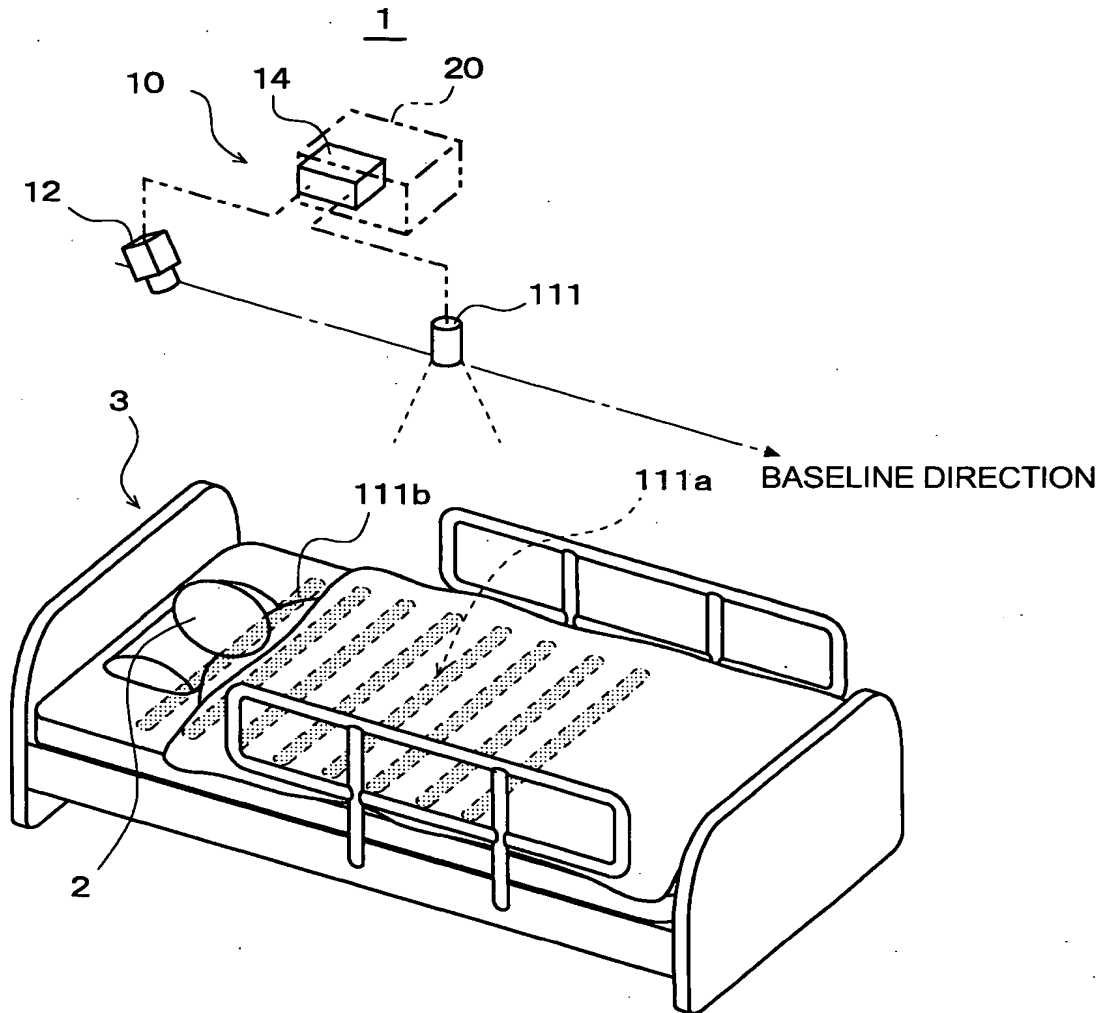

T4/14

FIG 15

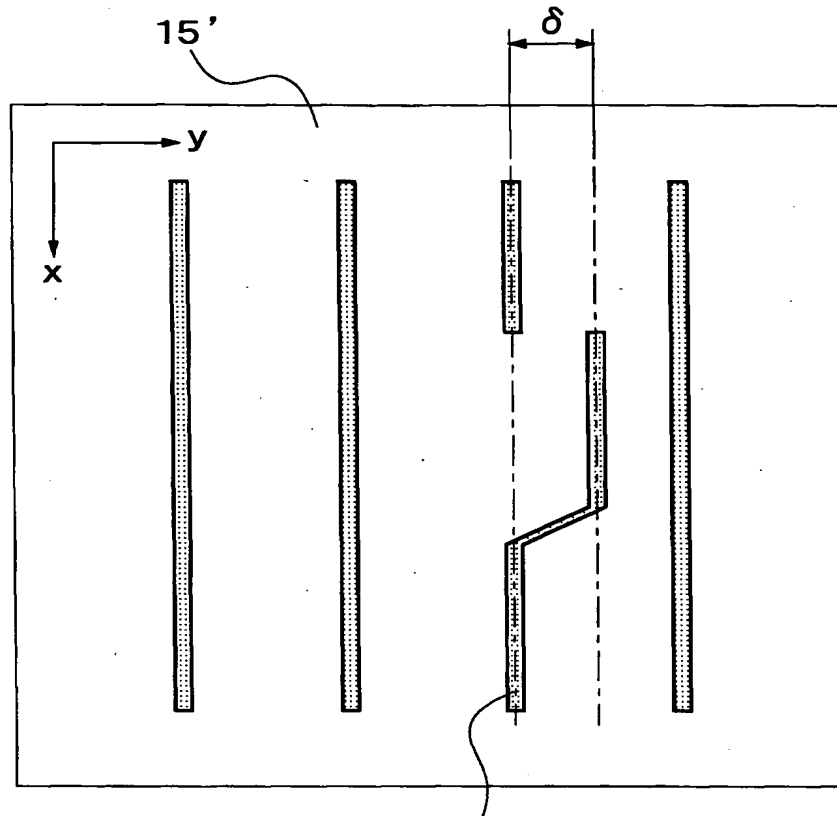

IMAGE OF BRIGHT LINE